Patient and Surgeon Candidacy for Transoral Endoscopic Thyroid Surgery

Fausto Fama¹ (10), Daqi Zhang² (10), Alessandro Pontin¹ (10), Özer Makay³ (10), Ralph P. Tufano⁴, (10) Hoon Yub Kim⁵ D, Hui Sun² D, Gianlorenzo Dionigi¹ D

Division for Endocrine and Minimally Invasive Surgery, Department of Human Pathology in Adulthood and Childhood "G. Barresi", University Hospital G. Martino, University of Messina, Messina, Italy

²Division of Thyroid Surgery, China-Japan Union Hospital Of Jilin University, Jilin Provincial Key Laboratory of Surgical Translational Medicine, Jilin Provincial Precision Medicine Laboratory of Molecular Biology and Translational Medicine on Differentiated Thyroid Carcinoma, Jilin, China

³Department of General Surgery, Ege University School of Medicine, İzmir, Turkey

⁴Department of Otolaryngology-Head and Neck Surgery, The Johns Hopkins University School of Medicine, Baltimore, USA Department of Surgery, KUMC Thyroid Center, Korea University Hospital, Korea University College of Medicine, Seoul, Korea

Invited Review

Abstract \

The transoral thyroidectomy (TT) is a feasible novel surgical procedure that does not need visible incisions, a truly cutaneous scar-free surgery. Inclusion criteria are (a) patients who have a ultrasonographically (US) estimated thyroid diameter not larger than 10 cm, (b) US estimated gland volume ≤45 mL, (c) nodule size ≤50 mm, (d) a benign tumor, such as a thyroid cyst, single-nodular goiter, or multinodular goiter, (e) follicular neoplasm, and (f) papillary microcarcinoma without evidence of metastasis. The procedure is carried out through a three-port technique placed at the

oral vestibule; one 10-mm port for a 30° endoscope and two additional 5-mm ports for dissecting and coagulating instruments. CO2 insufflation pressure is set at 6 mmHg. An anterior cervical subplatysmal space is created from the oral vestibule down to the sternal notch, laterally to the sternocleidomastoid muscle medial edges. TT is done fully endoscopically using conventional endoscopic instruments.

Keywords: Transoral endoscopic thyroidectomy, patient and surgeon candidacy, vestibular approach, learning curve

Introduction

Transoral thyroid surgery represents the new frontier in this subset of endocrine surgery. Aesthetic results have a more important role day by day and the request for scar-less surgery or natural orifice transluminal endoscopic surgery (NOTES) is increasing.

Technical advantages

The transoral endoscopic thyroidectomy by vestibular approach (TOETVA) seems to show a greater feasibility related to a limited complication rate compared to the other approaches such as Mini-Invasive Video-Assisted Thyroidectomy (MIVAT) and retroauricular, axillary or bilateral axillo-breast approach (BABA) which are still in use and the abandoned sublingual approach. Particularly, this technique allows a cranio-caudal gland removal as well as a close and bilateral access to the anterior neck structures, minimizing the extent of dissection and post-operative pain (1-10).

Indications

Currently, TOETVA inclusion criteria are the following: i) imaging findings such as an overall gland diameter ≤10 cm, a thyroid volume ≤45 mL, a dominant nodule not larger than 50 mm; ii) benign uni- or multinodular goiter, and cytologically suspicious lesions assessed as Bethesda category 3 or 4; iii) malignant lesions namely papillary microcarcinoma (diameter ≥1 cm) with no clinico-radiological evidence of local or distant spread; iiii) patient preference to get better aesthetic clinical outcomes. Patients for which is not recommended TOETVA are those affected by: i) poorly differentiated or undifferentiated neoplasms, with or without extrathyroidal posterior extension; ii) nodal metastases; iii) wide goiter and Grave's disease (11, 12).

Patient and surgeon candidacy

The correct patient and surgeon candidacy for TOETVA procedure is essential (Table 1-4). To achieve an optimal learning curve, it is advisable to start with a "simple" patient, e.g. a female with regular neck length and normal weight (body

ORCID IDs of the authors:

F.F. 0000-0002-9017-1991; D.Z. 0000-0001-8214-1971: A.P. 0000-0001-8904-5114; Ö.M. 00000-0002-6660-6748; R.P.T. 0000-0002-2219-3208; H.Y.K. 0000-0002-6731-3912; H.S. 0000-0002-6731-3912; G.D. 0000-0003-0864-6087.

Cite this article as: Fama F, Zhang D, Pontin A. Makav Ö. Tufano RP. Kim HY. et al. Patient and Surgeon Candidacy for Transoral Endoscopic Thyroid Surgery. Turk Arch Otorhinolaryngol 2019; 57(2): 105-8.

Corresponding Author:

Daqi Zhang; daqizhang@yeah.net

Received Date: 15.02.2019 **Accepted Date: 26.02.2019** Available Online Date: 27.06.2019 DOI: 10.5152/tao.2019.18191





Content of this journal is licensed under a Creative Commons Attribution 4.0 International License. Available online at www.turkarchotolarvngol.net

Table 1. How to choose the TOETVA patient for the beginner?

- Uncomplicated thyroid nodule*
- · No obesity or not too short neck
- ASA 1
- · No contraindication for nasotracheal intubation
- · Preoperative laryngeal examination
- · Right hand surgeon should start operate with right thyroid nodule
- · Right lobectomy, female

*Uncomplicated thyroid nodule: Not to small and not too big. 3 cm nodule is appropriate: (a) easy to see endoscopically; (b) It isn't difficult to dissect; (c) It isn't too hard to handle when you look for the recurrent laryngeal nerve; (d) It isn't too complicated to put the nodule into the endobag and remove from the vestibule. Furthermore, proper location of nodule: (a) Not too low (near the suprasternal notch); (b) Not too high (upper pole dissection); (c) It should be not too deep (posterior lobe), not adhere carotid sheath, hide underneath muscles or difficult to palpate

Table 2. Male TOETVA patient is more challenging

- · Chin to neck region step
- Be careful, more robust tissues
- · Laryngeal prominence/thyroid cartilage
- · Larger in adult men
- · Interferes with vision
- · Interferes with instrumentation

Table 3. Left TOETVA more challenging

- · Right hand surgeon
- Instruments interbreed
- · (Male patient) laryngeal prominence

Table 4. Transoral thyroid surgeon

General surgeon

- Wide experience in open thyroid surgery
- · Training in endoscopic thyroidectomy
- Familiarity in laparoscopy (retroperiotoneal)

Head and Neck surgeon

- · Wide experience in open thyroid surgery
- · Training in endoscopic thyroidectomy
- · Familiarity in endoscopy (sinus surgery)

mass index comprised between 18.5 to 25), without co-morbidities (American Society of Anesthesiologists or ASA score equal to 1), with no contraindications to nasotracheal intubation or preoperative laryngeal abnormalities. For the surgeons, a right-handed surgeon should start operating a right thyroid nodule, somewhat beginning with a right lobectomy to avoid instruments interbreeding which can occur on the left. At the end of the learning process, it is also possible to carry out the procedure bilaterally, keeping the gland intact or more commonly dividing it into two specimens following the gland isthmus section (13-21).

The first to report a large series (i.e. 60 patients) of patients treated by TOETVA was Anuwong (22) in 2016. More recently, in a high-volume endocrine surgery center, the central nodal dissection of the neck has also been reported (23-25). This patient population expansion is also due to the introduction into the surgical practice of intraoperative intermittent or continuous neuromonitoring (26, 27).

Operative steps of TOETVA

The operative approach expect the patient in supine position, nasotracheally intubated with nerve monitoring tube, and with a suitable eyelid closure to prevent postoperative chemical conjunctivitis. To place the trocars we first make three incisions in the oral vestibule, a broader transversal anteriorly (about 1 cm) to the lower lip frenulum for the 10 mm-trocar and two smaller longitudinal, for two 5 mm-trocars, laterally and on both sides to the point where the mental nerve emerges, approximately before the 4th tooth, on the left and on the right from the midline respectively (Figure 1a). The latter two trocars are thus positioned laterally to prevent the risk of mental nerve injuries and to allow a greater range of movement of surgical instruments. By means of a hydrodissection, done with a Verres needle and using about 60-70 mL of physiologic serum, we create a subplatysmal space, subsequently enlarged in both sides by a specific vascular tunnellizator. Overcoming the chin is a crucial, since the dissection plane must be deep enough not to cause skin retraction or risk skin perforation. After having positioned the three trocars, the 10mm-trocar for the 0-30° endoscopic optics managed by the assistant and two 5mm-trocars for grasping and coagulating instruments used by the first surgeon, a CO₂-insufflation is delivered in order to obtain a constant pressure of six mmHg in the operating space. Additionally, by means of three non-resorbable stitches and an appropriate traction on the flap, a wider surgical field is maintained. At the end of the monolateral or bilateral procedure, a careful control of parathyroid glands integrity and hemostasis is performed. Finally a post-dissection functional verification of recurrent laryngeal nerve (RLN) and vagus nerve, by means of a percutaneous intraoperative neuromonitoring probe is carried out. For bilateral procedures, a pre-dissection evaluation, as early as possible, is always mandatory to avoid a bilateral nerve injury. In fact, in the event of a significant reduction or loss of the neuromonitoring signal, it is strongly forbidden to dissect the contralateral side. In this case, a completion thyroidectomy will be made afterwards in a second surgical intervention, so-called stage-thyroidectomy (11). To extract the operative specimen, inserted into an endobag, the median incision is used, pulling gently with circular movements. Then we proceed to the suture of the mucous incisions with resorbable stitches (Figure 1b) (11, 28).

Postoperative management and follow-up

In the post-operative course of TOETVA, patients leave their bed after the 4th hour and feed in the day of surgery; moreover, this technique does not require any dressing, but only the use of non-alcoholic mouthwash for 5-7 days, three times a day. An oral antibiotic-therapy is recommended for at least five days. Specific transient sequelae, that generally resolves spontaneously, may occur, as cervical bruise, mild emphysema, or slight paresthesia.

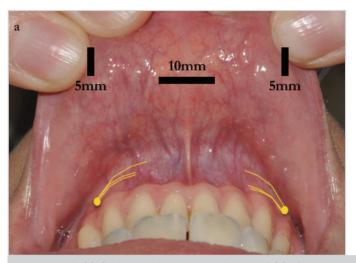

Figure 1. a, b. (a) Oral vestibule incisions scheme and (b) after suturing

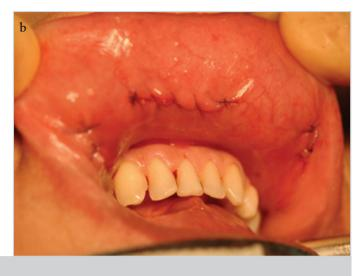

Complication rates

Post-operative sequelae of TOETVA such as RLN injuries and hypoparathyroidism are similar in rates when compared with open procedures. Bleeding despite is a rare, but life-threatening complication (11). The eventual urgent evacuation of the compressive hematoma following TOETVA, imposes a longer time than the open technique having to create cervical access ex novo. After a first unilateral TOETVA procedure, an endoscopic thyroidectomy of completion is not recommended and the traditional technique is preferable (11).

Discussion and Conclusion

Firstly, Gagner (29) in 1996 described the thyroid surgery performed by a minimally invasive approach. Later, many other endoscopic techniques, some of which are still in use today were described and applied in order to improve the aesthetic results (considering the high visibility of a scar in the anterior region of the neck) and reduce tissue dissection, bleeding, post-operative pain and hospital stay (1-4). By default, minimally invasive surgery of the thyroid includes all endoscopic standardisable procedures that minimize or eliminate visible scars, reduce the distance between the surgical access and the gland, allow an image magnification such as to prevent vascular o neural damage by means of an early identification of these structures of the neck.

Some of these techniques, as BABA or axilla technique, require rather remote access and cause extensive tunneling flap dissection, increasing the risk of instrumental interferences and complications such as extensive areas of paresthesia (3, 4).

Transoral endoscopic thyroidectomy by vestibular approach provides a midline approach with a close access to the gland resulting in a smaller flap dissection, a better cranio-caudal perspective for gland removal, and less surgical instrumental difficulties, and its learning curve could be shorter than other minimally invasive techniques (13, 16, 18).

It is evident that it is necessary to begin this surgery with non-complex patients, i.e. non-obese, with necks not too short, without any comorbidities or laryngeal abnormalities, affected by thyroid benign pathologies and with dominant nodules not too large (11, 21).

It is also recommended, for right-handed surgeons that it is appropriate to begin with the dissection of right nodules so as not to be hindered by the problem of the interweaving of the instruments, which occurs specifically for the left side dissections (12).

Transoral endoscopic thyroidectomy by vestibular approach represents a safe approach and is very appreciated by the patients. Among the transoral endoscopic thyroidectomies it guarantees better cosmetic outcomes, keeping a low complication rate like the standard open procedure. Specific training is needed to acquire good dexterity.

Peer-review: This manuscript was prepared by the invitation of the Editorial Board and its scientific evaluation was carried out by the Editorial Board.

Author Contributions: Concept - G.D., D.Z., H.S., H.Y.K., O.M., R.P.T.; Design - G.D., D.Z., H.S., H.Y.K., O.M., R.P.T.; Supervision - G.D., D.Z., H.S., H.Y.K., O.M., R.P.T.; Resource - G.D., D.Z., F.F., A.P.; Materials - G.D., D.Z., F.F., A.P.; Data Collection and/or Processing - G.D., D.Z., F.F., A.P.; Analysis and/or Interpretation - G.D., D.Z., F.F., A.P.; Literature Search - G.D., F.F., D.Z., A.P.; Writing - G.D., F.F., D.Z., A.P.; Critical Reviews - G.D., D.Z., H.S., H.Y.K., O.M., R.P.T., F.F., A.P.

Conflict of Interest: The authors have no conflicts of interest to declare.

Financial Disclosure: The authors declared that this study has received no financial support.

References

- Miccoli P, Berti P, Conte M, Bendinelli C, Marcocci C. Minimally invasive surgery for thyroid small nodules: preliminary report. J Endocrinol Invest 1999; 22: 849-51. [CrossRef]
- 2. Ikeda Y, Takami H, Niimi M, Kan S, Sasaki Y, Takayama J. Endoscopic thyroidectomy by the axillary approach. Surg Endosc 2001; 15: 1362-4. [CrossRef]
- 3. Choe JH, Kim SW, Chung KW, Park KS, Han W, Noh DY, et al. Endoscopic thyroidectomy using a new bilateral axillo-breast approach. World J Surg 2007; 31: 601-6. [CrossRef]

- 4. Wang C, Feng Z, Li J, Yang W, Zhai H, Choi N, et al. Endoscopic thyroidectomy via areola approach: summary of 1,250 cases in a single institution. Surg Endosc 2015; 29: 192-201. [CrossRef]
- Dralle H. Impact of modern technologies on quality of thyroid surgery. Langenbecks Arch Surg 2006; 391: 1-3. [CrossRef]
- Witzel K, von Rahden BH, Kaminski C, Stein HJ. Transoral access for endoscopic thyroid resection. Surg Endosc 2008; 22: 1871-5. [CrossRef]
- Benhidjeb T, Wilhelm T, Harlaar J, Kleinrensink GJ, Schneider TA, Stark M. Natural orifice surgery on thyroid gland: totally transoral video-assisted thyroidectomy (TOVAT): report of first experimental results of a new surgical method. Surg Endosc 2009; 23: 1119-20. [CrossRef]
- 8. Wilhelm T, Metzig A. Endoscopic minimally invasive thyroidectomy (eMIT): a prospective proof-of-concept study in humans. World J Surg 2011; 35: 543-51. [CrossRef]
- Liu E, Qadir Khan A, Niu J, Xu Z, Peng C. Natural orifice total transtracheal endoscopic thyroidectomy surgery: first reported experiment. J Laparoendosc Adv Surg Tech A 2015; 25: 586-91. [CrossRef]
- Park JO, Kim MR, Kim DH, Lee DK. Transoral endoscopic thyroidectomy via the trivestibular route. Ann Surg Treat Res 2016; 91: 269-72. [CrossRef]
- Dionigi G, Lavazza M, Bacuzzi A, Inversini D, Pappalardo V, Tufano RP, et al. Transoral endoscopic thyroidectomy vestibular approach (TOETVA): From A to Z. Surg Technol Int 2017; 30: 103-12.
- 12. Dionigi G, Tufano RP, Russell J, Kim HY, Piantanida E, Anuwong A. Transoral thyroidectomy: ad-vantages and limitations. J Endocrinol Invest 2017; 40: 1259-63. [CrossRef]
- 13. Razavi CR, Vasiliou E, Tufano RP, Russell JO. Learning curve for transoral endoscopic thyroid lobectomy. Otolaryngol Head Neck Surg 2018; 159: 625-9. [CrossRef]
- 14. Wu YJ, Chi SY, Elsarawy A, Chan YC, Chou FF, Lin YC, et al. What is the appropriate nodular diameter in thyroid cancer for extraction by transoral endoscopic thyroidectomy vestibular approach without breaking the specimens? A surgicopathologic study. Surg Laparosc Endosc Percutan Tech 2018; 28: 390-3. [CrossRef]
- Razavi CR, Russell JO. Indications and contraindications to transoral thyroidectomy. Ann Thyroid 2017; 2(5). pii: 12. [Epub 2017] doi: 10.21037/aot.2017.10.01. [CrossRef]

- 16. Dionigi G, Chai YJ, Tufano RP, Anuwong A, Kim HY. Transoral endoscopic thyroidectomy via a vestibular approach: why and how? Endocrine 2018; 59: 275-9. [CrossRef]
- 17. Shan L, Liu J. A systemic review of transoral thyroidectomy. Surg Laparosc Endosc Percutan Tech 2018; 28: 135-8. [CrossRef]
- 18. Dionigi G, Lavazza M, Wu CW, Sun H, Liu X, Tufano RP, et al. Transoral thyroidectomy: why is it needed? Gland Surg 2017; 6: 272-6. [CrossRef]
- 19. Bakkar S, Al Hyari M, Naghawi M, Corsini C, Miccoli P. Transoral thyroidectomy: a viable surgical option with unprecedented complications-a case series. J Endocrinol Invest 2018; 41: 809-13. [CrossRef]
- 20. Anuwong A, Kim HY, Dionigi G. Transoral endoscopic thyroidectomy using vestibular approach: updates and evidences. Gland Surg 2017; 6: 277-84. [CrossRef]
- 21. Anuwong A, Ketwong K, Jitpratoom P, Sasanakietkul T, Duh QY. Safety and outcomes of the transoral endoscopic thyroidectomy vestibular approach. JAMA Surg 2018; 153: 21-7. [CrossRef]
- 22. Anuwong A. Transoral endoscopic thyroidectomy vestibular approach: A series of the first 60 human cases. World J Surg 2016; 40: 491-7. [CrossRef]
- 23. Inabnet WB 3rd, Suh H, Fernandez-Ranvier G. Transoral endoscopic thyroidectomy vestibular approach with intraoperative nerve monitoring. Surg Endosc 2017; 31: 3030. [CrossRef]
- 24. Dionigi G, Wu CW, Tufano RP, Rizzo AG, Anuwong A, Sun H, et al. Monitored transoral endoscopic thyroidectomy via long monopolar stimulation probe. J Vis Surg 2018; 4: 24. [CrossRef]
- 25. Zhang D, Li S, Dionigi G, Wang T, Zhang J, Xue G, et al. Feasibility of continuous intraoperative neural monitoring during transoral endoscopic thyroidectomy vestibular approach in a porcine model. J Laparoendosc Adv Surg Tech A 2018. [Epub ahead of print] doi: 10.1089/lap.2018.0054. [CrossRef]
- Razavi CR, Fondong A, Tufano RP, Russell JO. Central neck dissection via the transoral approach. Ann Thyroid 2017; 2: 11. [CrossRef]
- 27. Chai YJ, Chung JK, Anuwong A, Dionigi G, Kim HY, Hwang KT, et al. Transoral endoscopic thyroidectomy for papillary thyroid microcarcinoma: initial experience of a single surgeon. Ann Surg Treat Res 2017; 93: 70-5. [CrossRef]
- 28. Dionigi G, Bacuzzi A, Lavazza M, Inversini D, Pappalardo V, Boni L, et al. Transoral endoscopic thyroidectomy via vestibular approach: operative steps and video. Gland Surg 2016; 5: 625-7. [CrossRef]
- 29. Gagner M. Endoscopic subtotal parathyroidectomy in patients with primary hyperparathyroidism. Br J Surg 1996; 83:875. [CrossRef]