Histopathologic Evaluation of Hyaluronic Acid and Plasma-Rich Platelet Injection into Rabbit Vocal Cords: An Experimental Study

Selmin Karataylı Özgürsoy¹ (), Fatma Tunçkaşık¹ (), M. Emin Tunçkaşık² (), Egemen Akıncıoğlu³ (), Handan Doğan⁴ (), Güçlü Kaan Beriat¹ ()

¹Department of Otolaryngology, Ufuk University Faculty of Medicine, Ankara, Turkey ²Department of Otolaryngology, Halil Şıvgın Çubuk State Hospital, Ankara, Turkey ³Department of Pathology, Gülhane Research and Training Hospital, Ankara, Turkey

⁴Department of Pathology, Ufuk University Faculty of Medicine, Ankara, Turkey

Objective: Various materials are used by otolaryngo-

logists for vocal cord injections in the management

of vocal cord paralysis. An ideal injection material

should be long-term effective, readily available, cheap,

easy to prepare, have no donor morbidity, easy to use,

biocompatible, resistant to resorption or migration,

and easy to extract during revision. In this study, we aimed to see the histopathological effects of hyaluro-

nic acid (HYA) and platelet-rich plasma (PRP) injections into the vocal cords of New Zealand rabbits.

Methods: PRP was injected into the right vocal cor-

ds of twelve rabbits, which was prepared from their

serum (PRP group). HYA was injected into the left

vocal cords of first six rabbits (numbered 1-6) (HYA

group), and the left vocal cords of the other six rabbits

(numbered 7-12) were followed with no intervention

(control group). Two months later, histomorphologi-

cal findings in the vocal cords were assessed by two

experienced pathologists in seven parameters: chronic

inflammation, mucosal atrophy, necrosis, neovascularization, fibrosis, foreign body reaction, and muscular

atrophy. They were scored double-blinded as negative

(0), mild (+1), moderate (+2), and severe (+3). Fisher's chi-square test was used to evaluate any statistical sig-

nificance among the three groups.

Abstract ▶

Original Investigation



ORCID IDs of the authors: S.K.Ö. 0000-0003-3272-492X; F.T. 0000-0002-3713-7874; M.E.T. 0000-0001-9702-9863; E.A. 0000-0003-1973-1279; H.D. 0000-0002-6622-3886; G.K.B. 0000-0003-1483-528X.

Cite this article as: Karataylı Özgürsoy

S, Tunçkaşık F, Tunçkaşık ME, Akıncıoğlu E, Doğan H, Beriat GK. Histopathologic Evaluation of Hyaluronic Acid and Plasma-Rich Platelet Injection into Rabbit Vocal Cords: An Experimental Study. Turk Arch Otorhinolaryngol 2018; 56: 30-5.

Corresponding Author: Selmin Karataylı Özgürsoy E-mail: selminkrt@hotmail.com

Received Date: 16.10.2017 Accepted Date: 18.01.2018 © Copyright 2018 by Official Journal of the Turkish

© Copyright 2018 by Official Journal of the Turkish Society of Otorhinolaryngology and Head and Neck Surgery Available online at www.turkarchotolaryngol.net D0I: 10.5152/tao.2018.2942

Introduction

Different kinds of materials are used by otolaryngologists for injection in the management of vocal cord paralysis. The first material used for this purpose was paraffin applied by Brüning in 1911 (1). Later in 1962 Arnold described the polytetrafluoroethylene (PTFE) injection which has been since commonly used for treating glottic incompetence (2-4). While chronic inflammation and fibrosis that develop after injection give the impression of a mass, this response can sometimes take an uncontrolled path and form giant-cell granuloma (teflonoma) (5, 6). Issues associated with the use of teflon has brought about a search for other injection materials since the early 1990s. **Results:** Chronic inflammation, mucosal atrophy, necrosis, foreign body reaction, and muscular atrophy parameters were scored as "0" for each preparate by both pathologists. For neovascularization and fibrosis, a stasistically significant difference was seen among the three groups (p<0.05). Neovascularization was increased in the PRP and HYA groups compared with the control group. No significant difference was observed in fibrosis when the groups were compared separately. After two months, two of the six vocal cords injected with HYA revealed HYA; however, none of the PRP-injected vocal cords showed PRP.

Conclusion: HYA and PRP can be safely injected into vocal cords. Our findings show that HYA is a biocompatible and safe injection material for clinical use. Only two of the six vocal cords showed HYA at the end of two months, suggesting that HYA is a short-term effective material. Similarly, PRP was also shown to be a short-term effective material and can be used in patients for testing purpose before using a long-term effective material. The advantages of PRP are that it is inexpensive, readily available, and completely inert as it is prepared from the subject itself.

Keywords: Vocal cord, hyaluronic acid, platelet-rich plasma, vocal cord paralysis

Ideally, the injection material should be long-acting, readily available and easy to prepare, not cause donor-site morbidity, be affordable, easy to use, tissue compatible and of similar characteristics with the vocal cord, be resistant to resorption or migration and easy to extract during revision. Until today, collagen-based products, autologous adipose tissue, carboxymethyl cellulose, calcium hydroxylapatite and hyaluronic acid (HA) have been the short- or long-acting materials widely used in clinical practice. Materials like embryonic stem cells, various growth factors, micronized dermis, platelet-rich plasma (PRP) are currently in experimentation phase. In this study, we investigated the histopathological effects of HA and PRP on the vocal cords of rabbits in a controlled comparative study.

Methods

The study was initiated after approval was obtained from the Ankara Animal Experimentation Local Ethics Committee (2015.02.23). Twelve New Zealand rabbits aged 3 to 5 years and weighing 4 to 6 kg were used in the study. All animals were treated in adherence to the conditions set forth in the Guide for the Care and Use of Laboratory Animals (www.nap. edu/catalog/5140.html).

Rabbits were anesthetized using 5mg/kg intramuscular xylazin HCL, 45mg/kg ketamin. Vocal cords of the rabbits were exposed with the help of a speculum placed on the mouth and a 0-degree endoscope (Storz endoscope 0 degree, 2.7 mm, Tuttlingen, Germany) was inserted (Figure 1).

PRP prepared from their own serum was injected into the right vocal cord of all 12 rabbits (Group 1). Of these 12, the left vocal cord of six rabbits were injected with HA (Restylane, Q-Med AB, Uppsala, Sweden) (Group 2) and the remaining six rabbits (rabbits 7 to 12) were monitored as control (Group 3) without injection to the vocal cord.

The rabbits were monitored for two months under conditions compliant with the guidelines of the ethics committee and without any problems. At the end of the two months the rabbits were sacrificed and the larynx of each was excised. Larynx tissues were fixed in 10% neutrally buffered formalin for 72 hours and vertically sectioned in two parts as left and right. The larynx was sampled in the coronal plane on both sides and sectioned into 5-mm slices after routine tissue processing. Samples were stained with Hematoxylin Eosin and Masson's Trichrome (MSC). Histomorphologic findings were evaluated using seven different parameters, namely: chronic inflammation, mucosal atrophy, necrosis, neovascularization, fibrosis, foreign body reaction, and muscular atrophy. Fibrosis was examined using MSC staining. All parameters were scored double blind by two experienced pathologists as follows: 0 negative (-), mild (+1), moderate (+2), and severe (+3). To achieve statistically significant results, parameters that had been scored as '0' and '1' were recorded as '0', and parameters that had been scored as '2' and '3' were recorded as '1' for statistical comparison. Fisher's Chi-square analysis was conducted to see whether there were any significant differences among the three groups, and chi-square test was performed to compare two groups at a time in parameters that showed significant differences.

Preparation of platelet-rich plasma

Under general anesthesia, 4cc blood was collected from the central ear artery of each rabbit into a sterile tube filled with 0.6cc anticoagulant citrate dextrose solution. The collected blood sample was placed in the centrifugal drum and centri-

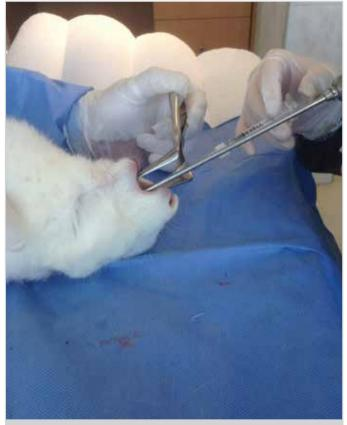

Figure 1. Exposition of rabbit vocal cord using a speculum and a 0-degree endoscope

fuged at 1500rpm for 15 minutes to separate the blood into three layers with the lowermost layer containing the red blood cells, the middle layer acellular plasma, and the upper layer plasma. The upper plasma layer was collected into a syringe and immediately injected into the targeted vocal cord.

Results

Scores recorded by the two observers for the parameters on each of the preparates were identical for '0' and '1', and no differences were found between the reduced '0' and '1' scores. These scores are given in Table 1 (dichotomous values). Chronic inflammation, mucosal atrophy, necrosis, foreign body reaction, muscular atrophy parameters were scored as '0' for each preparate by both observers. Statistically significant differences were found among the three groups in two of the parameters: neovascularization and fibrosis (p<0.05). Compared to Group 3 (control group), neovascularization was seen to have significantly increased in Group 1 (PRP group) and in Group 2 (HA group). No significant differences were found in two-group comparisons for fibrosis.

While injection material was observed in two of the six vocal cords injected with HA, residual material was not observed in any of the 12 vocal cords injected with PRP. Samples of histopathological results of all groups are given in Figures 2-4.

Group Nr	Mucosal atrophy	Chronic inflammation	Necrosis	Neovascularization	Fibrosis	Foreign body reaction	Gland atrophy	Muscular atrophy
1	0	0	0	1	0	0	1	0
1	0	0	0	0	0	0	1	0
1	0	0	0	1	1	0	1	0
1	0	0	0	1	1	0	1	0
1	0	0	0	1	1	0	1	0
1	0	0	0	1	1	0	1	0
1	0	0	0	1	0	0	0	0
1	0	0	0	1	0	0	0	0
1	0	0	0	1	0	0	1	0
1	0	0	0	1	1	0	0	0
1	0	0	0	0	0	0	0	0
1	0	0	0	1	0	0	0	0
2	0	0	0	1	0	0	0	0
2	0	0	0	1	0	0	0	0
2	0	0	0	0	0	0	0	0
2	0	0	0	1	0	0	0	0
2	0	0	0	1	0	0	0	0
2	0	0	0	1	0	0	0	0
3	0	0	0	0	0	0	0	0
3	0	0	0	0	0	0	0	0
3	0	0	0	0	0	0	0	0
3	0	0	0	0	0	0	0	0
3	0	0	0	0	0	0	0	0
3	0	0	0	0	0	0	0	0

Table 1. Histopathological evaluation scores for each vocal cord by the two pathologists

Group 1: Platelet-rich plasma injection; Group 2: Hyaluronic acid injection; Group 3: Control group

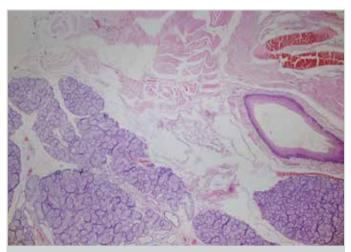

Figure 2. Hematoxylin eosin staining of $10^{\mbox{\tiny th}}$ right vocal cord, x40

Discussion

Phonation is key for effective communication and possible with fully functioning vocal cords. Functional and morphologic changes in the vocal cords due to reasons like vocal cord traumas, recurrent laryngeal nerve traumas during surgery, or radiotherapy can cause dysphonia. Medialization of a paralytic vocal cord can enhance the life quality of patients. Ideal injection materials are being explored in experimental studies for the purposes of clinical use.

Whereas the canine is the most suitable subject model for studies conducted with animals in that their larynx size is similar to that of humans, the high cost of this model and the need to use as many subjects as possible, as well as the need for long-term monitoring for increased reliability has limited its usage in studies (7, 8). To date New Zealand rabbits have been used in many phonosurgical studies (2, 9, 10).

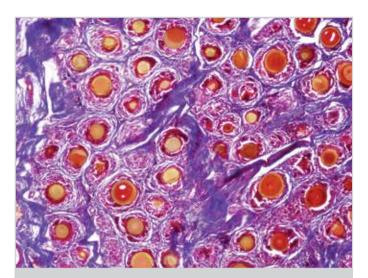

Figure 3. Hematoxylin eosin staining of 4th left vocal cord, x100

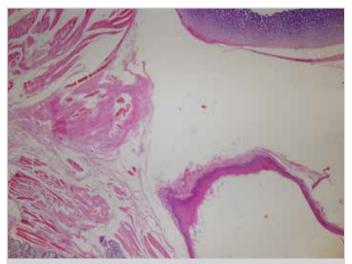

Figure 4. Hematoxylin cosin staining of 10^{th} left vocal cord (control), x40

That HA is readily available and easy to administer, can be preserved at room temperature, is biocompatible, causes less immune response, is non-carcinogenic, does not cause infection has made it a commonly used material in both clinical practice and animal model studies (11-16). In this study, when examined two months after injection, chronic inflammation, mucosal atrophy, necrosis, foreign body reaction or muscular atrophy in the vocal cords was not observed in any of the groups including the HA group. Compared to the control group, only increased neovascularization was observed in the vocal cords injected with HA. These results are consistent with those of the other studies reported on HA injection and demonstrate that HA can be used in clinical practice as a biocompatible and safe injection material (11, 12). That HA was identified in only two of the six vocal cords at the end of the two months demonstrated that HA can be used as a short-acting material.

Platelet-rich plasma is essentially a concentrate of autologous platelets and rich in PDGF, TGFb1, VEGF and EGF growth factors produced by these platelets (17). There are studies demonstrating that each of these polypeptides has various roles in accelerated wound healing, enhanced immune response, increased angiogenesis, and enhanced bone regeneration (18-20).

There are also clinical studies which demonstrate the wound healing ability of PRP (18, 21-23). In animal model studies, histologic evaluations have shown PRP to enhance fibroblastic and endothelial cell formation, increase neovascularization and improve granulation tissue formation (18, 24-27). An animal model study has histologically demonstrated the effectiveness of PRP injection in vocal cord wound healing (28). In our study, no chronic inflammation, mucosal atrophy, necrosis, foreign body reaction or muscular atrophy was identified in any of the vocal cords two months after PRP injection. With respect to the other parameters, neovascularization and fibrosis, no significant differences were observed between the PRP and HA groups. These results demonstrate that HA, like PRP, is a biocompatible and safe material. Neovascularization was observed to have increased in the PRP group vs. the control group. This result is consistent with other studies that have shown PRP to increase neovascularization (18, 24-27).

At the end of two months no residual material was observed in any of the 12 vocal cords injected with PRP. This result shows that PRP is a short-acting material and can be a safe option in short-term administrations for testing purposes before deciding on a long-acting material. The benefits of PRP are its affordability, availability, and that it does not cause immune response since is obtained from the organism itself.

Conclusion

Hyaluronic acid and PRP are short-acting, reliable and biocompatible materials that can be clinically used in vocal cord injections. Apart from the absence of unfavorable outcomes such as foreign body reaction, inflammation, necrosis, their ease of access and administration make these two materials preferable options. Further studies conducted with more subjects and using other injection materials can further orient future clinical practices.

Ethics Committee Approval: Ethics committee approval was received for this study from the ethics committee of Ankara University Animal Studies Research Committe (Date: 11/02/2015 Number: 2015-2-26).

Informed Consent: N/A.

Peer-review: Externally peer-reviewed.

Author Contributions: Concept - S.K.Ö., F.T., E.T., E.A., H.D., K.B.; Design - S.K.Ö., F.T., E.T., E.A., H.D., K.B.; Supervision - S.K.Ö., F.T., E.T., E.A., H.D., K.B; Resource - S.K.Ö, F.T., E.T., E.A., H.D., K.B.; Materials - S.K.Ö., F.T., E.T., E.A., H.D., K.B.; Data Collection and/or Processing - S.K.Ö., F.T., E.T., E.A., H.D., K.B.; Analysis and/ or Interpretation - S.K.Ö., F.T., E.T., E.A., H.D., K.B.; Literature Search - S.K.Ö., F.T., E.T., E.A., H.D., K.B.; Writing - S.K.Ö., F.T., E.T., E.A., H.D., K.B.; Critical Reviews - S.K.Ö., F.T., E.T., E.A., H.D., K.B.

Acknowledgement: The authors thank to Assist. Prof. Aslihan Alhan for her help in statistical analysis.

Conflict of Interest: No conflict of interest was declared by the authors.

Financial Disclosure: The authors declared that this study has received no financial support.

References

- Brünings W. Über eine neue Behandlungsmethode der Rekurrenslahmung. Verh Dtsch Laryngol 1911; 18: 93-151.
- Arnold GE. Vocal rehabilitation of paralytic dysphonia. I. Cartilage injection into a paralyzed vocal cord. Arch Otolaryngol 1955; 62: 1-17. [CrossRef]
- Rubin HJ. Misadventures with injectable polytef (Teflon). Arch Otolaryngol 1975; 101: 114-6. [CrossRef]
- Siegler J. Rehabilitation of voice after recurrent laryngeal nerve paralysis using teflon suspension. J Laryngol Otol 1967; 81: 1121-9. [CrossRef]
- Malizia AA Jr, Reiman HM, Myers RP, Sande JR, Barham SS, Benson RC Jr, et al. Migration and granulomatous reaction after periurethral injection of polytef (Teflon). JAMA 1984; 251: 3277-81. [CrossRef]
- Stone JW, Arnold GE, Stephens CB. Intracordal polytef (Teflon) injection. Histologic study of three further cases. Arch Otolaryngol 1970; 91: 568-74. [CrossRef]
- Hsiao TY, Liu CM, Luschei ES, Titze IR. The effect of cricothyroid muscle action on the relation between subglottal pressure and fundamental frequency in an in vivo canine model. J Voice 2001; 15: 187-93. [CrossRef]
- Cox KA, Alipour F, Titze IR. Geometric structure of the human and canine cricothyroid and thyroarytenoid muscles for biomechanical applications. Ann Otol Rhinol Laryngol 1999; 108: 1151-8. [CrossRef]
- Flint PW, Corio RL, Cummings CW. Comparison of soft tissue response in rabbits following laryngeal implantation with hydroxylapatite, silicone rubber, and teflon. Ann Otol Rhinol Laryngol 1997; 106: 399-407. [CrossRef]
- Caballero M, Bernal-Sprekelsen M, Calvo C, Farrè X, Quintó L, Alòs L. Polydimethylsiloxane versus polytetrafluoroethylene for vocal fold medialization: histologic evaluation in a rabbit model. J Biomed Mater Res B Appl Biomater 2003; 67: 666-74. [CrossRef]
- 11. Perazzo PS, Duprat Ade C, Lancelotti C, Donati F. A study of the histological behavior of a rabbit vocal fold after a hyaluronic acid injection. Braz J Otorhinolaryngol 2007; 73: 171-8. [CrossRef]
- Perazzo PS, Duprat Ade C, Lancellotti CL. Histological behavior of the vocal fold after hyaluronic acid injection. J Voice. 2009; 23: 95-8. [CrossRef]

- Hallén L, Testad P, Sederholm E, Dahlqvist A, Laurent C. DiHA (dextranomers in hyaluronan) injections for treatment of insufficient closure of the vocal folds: early clinical experiences. Laryngoscope 2001; 111: 1063-7. [CrossRef]
- Manna F, Dentini M, Desideri P, De Pità O, Mortilla E, Maras B. Comparative chemical evaluation of two commercially available derivatives of hyaluronic acid (hylaform from rooster combs and restylane from streptococcus) used for soft tissue augmentation. J Eur Acad Dermatol Venereol 1999; 13: 183-92. [CrossRef]
- Olenius M. The first clinical study using a new biodegradable implant for the treatment of lips, wrinkles, and folds. Aesthetic Plast Surg 1998; 22: 97-101. [CrossRef]
- Hertegård S, Hallén L, Laurent C, Lindström E, Olofsson K, Testad P, et al. Cross-linked hyaluronan used as augmentation substance for treatment of glottal insufficiency: safety aspects and vocal fold function. Laryngoscope 2002; 112: 2211-9. [CrossRef]
- Karataylı Özgürsoy S, Tunçkaşık ME, Tunçkaşık F, Akıncıoğlu E, Doğan H, Kocatürk S. Platelet-Rich Plasma Application for Acute Tympanic Membrane Perforations. J Int Adv Otol. 2017; 13: 195-9. [CrossRef]
- Sommeling CE, Heyneman A, Hoeksema H, Verbelen J, Stillaert FB, Monstrey S. The use of platelet-rich plasma in plastic surgery: a systematic review. J Plast Reconstr Aesthet Surg. 2013; 66: 301-11. [CrossRef]
- Chang SH, Hsu YM, Wang YJ, Tsao YP, Tung KY, Wang TY. Fabrication of pre-determined shape of bone segment with collagen-hydroxyapatite scaffold and autogenous platelet-rich plasma. J Mater Sci Mater Med. 2009; 20: 23-31. [CrossRef]
- Marx RE, Carlson ER, Eichstaedt RM, Schimmele SR, Strauss JE, Georgeff KR. Platelet-rich plasma: Growth factor enhancement for bone grafts. Oral Surg Oral Med Oral Pathol Oral Radiol Endod. 1998; 85: 638-46. [CrossRef]
- 21. Kazakos K, Lyras DN, Verettas D, Tilkeridis K, Tryfonidis M. The use of autologous PRP gel as an aid in the management of acute trauma wounds. Injury 2009; 40: 801-5. [CrossRef]
- 22. Saad Setta H, Elshahat A, Elsherbiny K, Massoud K, Safe I. Platelet-rich plasma versus platelet-poor plasma in the management of chronic diabetic foot ulcers: a comparative study. Int Wound J 2011; 8: 307-12. [CrossRef]
- Knighton DR, Ciresi K, Fiegel VD, Schumerth S, Butler E, Cerra F. Stimulation of repair in chronic, nonhealing, cutaneous ulcers using platelet-derived wound healing formula. Surg Gynecol Obstet 1990; 170: 56-60.
- Pietramaggiori G, Kaipainen A, Czeczuga JM, Wagner CT, Orgill DP. Freeze-dried platelet-rich plasma shows beneficial healing properties in chronic wounds. Wound Repair Regen 2006; 14: 573-80. [CrossRef]
- Pietramaggiori G, Scherer SS, Mathews JC, Alperovich M, Yang HJ, Neuwalder J, et al. Healing modulation induced by freeze-dried platelet-rich plasma and micronized allogenic dermis in a diabetic wound model. Wound Repair Regen 2008; 16: 218-25. [CrossRef]
- Pietramaggiori G, Scherer SS, Mathews JC, Gennaoui T, Lancerotto L, Ragno G, et al. Quiescent platelets stimulate angiogenesis and diabetic wound repair. J Surg Res 2010; 160: 169-77. [CrossRef]

- 27. Takikawa M, Nakamura S, Nakamura S, Nambu M, Ishihara M, Fujita M, et al. Enhancement of vascularization and granulation tissue formation by growth factors in human platelet-rich plasma-containing fragmin/protamine microparticles. J Biomed Mater Res B Appl Biomater 2011; 97: 373-80. [CrossRef]
- Woo SH, Jeong HS, Kim JP, Koh EH, Lee SU, Jin SM, et al. Favorable vocal fold wound healing induced by platelet-rich plasma injection. Clin Exp Otorhinolaryngol. 2014; 7: 47-52. [CrossRef]