A Rare Tumor of the Retropharyngeal Area: Solitary Fibrous Tumor

Case Report

Ali Bayram¹, Celalettin Cihan², Murat Doğan¹, Ebru Akay³, Ali Koç⁴, Mehmet Kalkan¹, İbrahim Özcan¹

¹Department of Otorhinolaryngology, Kayseri Training and Research Hospital, Kayseri, Turkey

²Department of Otorhinolaryngology, İbni Sina Hospital, Kayseri, Turkey

³Department of Pathology, Kayseri Training and Research Hospital, Kayseri, Turkey

⁴Department of Radiology, Kayseri Training and Research Hospital, Kayseri, Turkey

Abstract >

We describe a case of retropharyngeal solitary fibrous tumor (SFT) in a 46-year-old female patient. Total removal of the tumor without any complications was performed by transoral surgery. Intraoral resection of retropharyngeal SFT can be preoperatively performed

by meticulous assessment of the extent and vasculature of the tumor with radiological guidance.

Keywords: Pharynx neoplasms, solitary fibrous tumor, surgery, oral

biopsy was not performed because of the possible increase in dyspnea because of edema. An inverted U-shaped pharyngeal mucosal incision was applied to access the mass. The tumor was apparently encapsulated and smooth-surfaced with a rubbery consistency. It was not adherent to adjacent structures but was too large to be removed in "en bloc" fashion with direct visualization; hence, piecemeal removal was adopted. Complete intraoral removal of the tumor was successfully performed without any complication, and macroscopically, the entire

mass was a 9×4×3-cm multi-lobulated solid tumor

with a whitish-grey color.

Microscopically, the tumor had a patternless pattern with proliferation of bland spindle and ovoid cells, accompanied by a collagenous stroma with branching hemangiopericytoma-like vessels (Figure 3a). Immunohistochemically, the neoplastic cells were strongly and diffusely positive for CD34 (Figure 3b), vimentin (Figure 3c), and Bcl-2 and were less than 1% positive for Ki67. These diverse histological and immunohistochemical findings resulted in a diagnosis of SFT. The patient had no signs of recurrence one year after the surgery in endoscopic and MRI examinations. Written informed consent was obtained from the patient.

Discussion

In the head and neck region, SFT was first described by Witkin and Rosai in 1991 (4). To date, a number of different sites of the head and neck have been reported, with a predominance in the oral cavity and sinonasal tract (5-7). SFTs usually constitute a slow-growing, mobile, submucosal, non-tender, and painless lesion in the head-neck region. As a slow-growing painless mass, SFT can reach a considerable size before presentation. In

Introduction

A solitary fibrous tumor (SFT) is a rare, benign, mesenchymal neoplasm that was first described in the pleura, in 1931 (1). Since 1931, it has been found in almost every organ, including the head and neck region. However, the presentation of SFT in the retropharyngeal area is extremely rare, with very few reports in English literature (2, 3).

Case Report

A 46-year-old female presented with a two-year history of mild inspiratory dyspnea and progressive dysphagia. The symptoms worsened in the last six months. Physical and endoscopic examination of the patient revealed a large, submucosal, and smooth-surfaced mass on the posterior pharyngeal wall with partial obstruction of the pharyngeal inlet (Figure 1). Doppler ultrasonography of the neck revealed an 88 (craniocaudal)×40 (anteroposterior)-mm solid, hypoechoic, well-circumscribed retropharyngeal mass without marked vascularity. No lymphadenopathy with pathological configuration was detected by Doppler ultrasonography. Magnetic resonance imaging (MRI) revealed a 10×64-cm well-circumscribed, submucosal, and retropharyngeal mass extending from the oropharynx to the level of the first tracheal ring with left-side predominance. The mass was hypointense on T1- and heterogeneously hyperintense on T2-weighted images (Figure 2a, b). Diffuse and prominent enhancement with gadolinium was also noted within the mass.

After a meticulous physical and radiological examination, total transoral removal of the tumor was planned under general anesthesia with written informed consent obtained from the patient to access the transcervical approach if necessary. Preoperative



This study was presented as an electronic poster in the 36th Turkish National Congress of Otolaryngology Head and Neck Surgery, 5-9 November 2014, Antalya, Turkey.

Address for Correspondence: Ali Bayram, Kayseri Eğitim ve Araştırma Hastanesi, Kulak Burun Boğaz Hastalıkları Kliniği, Kayseri, Turkev

Phone: +90 352 336 88 84 E-mail: dralibayram@gmail.com Received Date: 19.02.2015 Accepted Date: 02.04.2015

© Copyright 2015 by Official Journal of the Turkish Society of Otorhinolaryngology and Head and Neck Surgery Available online at www.turkarchotorhinolaryngol.org DOI:10.5152/tao.2015.969 the reported retropharyngeal cases, SFT usually presents with symptoms of dysphagia and dyspnea because of obstruction of the nasopharynx and oropharynx (2, 3). In this case, the lesion caused mild inspiratory dyspnea and progressive dysphagia, which dramatically improved after surgical removal.

Radiological studies have a critical role in ensuring an appropriate treatment plan for these rare tumors, although there are no absolutely distinctive radiological findings. A smooth soft-tissue mass with adjacent expansile bone and cartilage remodeling can be demonstrated on computed tomography (CT) scans, depending on the location. The MRI findings of SFTs show a well-circumscribed, solid mass, which is hypo- to iso-intense on T1-weighted images with variable hypointense or more frequently, hyperintense on T2-weighted images (8). Although intense contrast

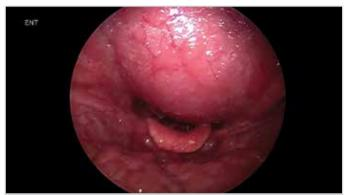

Figure 1. Endoscopic examination revealed a large, submucosal, and smooth-surfaced mass on the posterior pharyngeal wall

enhancement on CT and MRI is the most consistent feature, variable enhancements due to scattered collagen and fibroblast components of the tumor have been reported (9). In the present case, the mass was hypointense on T1- and heterogeneous-hyperintense on T2-weighted images in the MRI findings. Diffuse and prominent enhancement with gadolinium was also noted within the mass.

The differential diagnosis of SFT includes fibrosarcomas, solitary myofibromas, metastatic malign mesotheliomas, synovial sarcomas, hemangiopericytomas, neurofibromas, and benign and malignant nerve sheath tumors (7). Although preoperative fine-needle aspiration biopsy or image-guided biopsy may be helpful for diagnosis, the definitive diagnosis of SFT can only be made by histological examination and immunohistochemical studies of the surgical specimen. In our case, preoperative biopsy was not performed because of the possible increase in dyspnea due to edema. The microscopic findings of SFT include the proliferation of ovoid or spindle-shaped cells randomly distributed in a patternless-pattern within a collagenous stroma of variable vascularity. SFT is characteristically positive for vimentin and CD34 but is generally negative for neural, melanoma, and muscle markers and cytokeratins (3). SFTs are usually considered to be benign neoplasms. Malignancy can occur in up to 10% of extrapleural SFTs. The histological features of malignant lesions are marked hypercellularity pleomorphism and greater than four mitoses per 10 high-power fields. A large tumor size is another indicator of the aggressiveness of the tumor (10). Metastasis to the lungs, liver, and bone has been reported; however, it is ex-

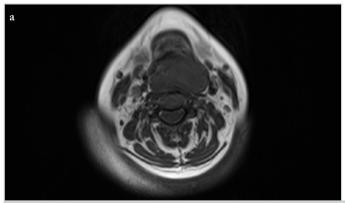

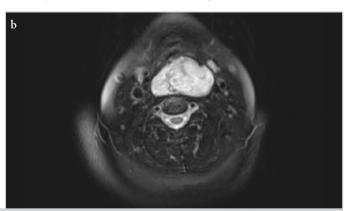

Figure 2. a, b. Axial fat-suppressed T2-weighted MRI (a) Sagittal fat-suppressed T2-weighted MRI (b)

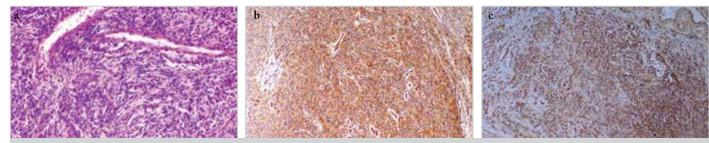

Figure 3. a-c. Higher magnification microphotograph demonstrating spindle and ovoid cells, without atypia and the presence of thin branching vessels within the tumor (hematoxylin-eosin stain, original magnification x200) (a). Positive immunohistochemical staining of the neoplastic cells for CD34 (original magnification x100) (b). Positive immunohistochemical staining of the neoplastic cells for vimentin (original magnification x100) (c).

ceptionally rare (11). No metastasis or malignant feature was detected in the present case.

A surgical approach with the guidance of imaging studies is the first choice of therapy, aas in previously reported cases of retropharyngeal SFT (2, 3). Right cervicotomy along the anterior border of the sternocleidomastoid muscle and transoral excision via a soft palate split approach have been used to remove the lesions in previously reported cases in this area (2, 3). Transoral excision of the mass without soft palate splitting was performed in the present case. The dense nature of the tumor with fibrotic coverage and well-defined boundaries facilitated the complete removal of the present tumor via the transoral approach. Radiotherapy and chemotherapy are not indicated in the treatment of SFT as long as total surgical resection can be performed (10). Long-term clinical follow-up is required because there are previously reported recurrent cases with malignant characteristics, even up to six years after surgical removal (12). In the present case, the patient did not require any adjuvant therapy because of total surgical removal of the tumor and absence of malignant features in the histopathological examination. No signs of recurrence were encountered in the one-year follow-up.

Conclusion

Intraoral resection of retropharyngeal SFT can be performed after meticulous preoperative assessment of the extent and vasculature of the tumor with radiological guidance.

Informed Consent: Written informed consent was obtained from the patient.

Peer-review: Externally peer-reviewed.

Author Contributions: Concept - A.B., C.C.; Design - A.B., C.C., İ.Ö.; Supervision - İ.Ö.; Funding - A.B., C.C., M.D., E.A., M.K., A.K., İ.Ö.; Materials - A.B., C.C., M.D., E.A., M.K., A.K., İ.Ö.; Data Collection and/or Processing - A.B., C.C., M.D., E.A., M.K., A.K., İ.Ö.; Analysis and/or Interpretation - A.B., C.C., M.D., E.A., M.K., A.K., Literature Review - A.B., C.C., M.D., E.A., M.K., A.K., İ.Ö.; Writing - A.B.; Critical Review - İ.Ö.

Conflict of Interest: No conflict of interest was declared by the authors.

Financial Disclosure: The authors declared that this study has received no financial support.

References

- Goldblum JR, Folpe AL, Weiss SW. Soft tissue tumors of intermediate malignancy of uncertain type. In: Enzinger and Weiss's Soft Tissue Tumors. 6th ed. New York: Elsevier; 2014. p.969-1027.
- Casani AP, Marchetti M, Dallan I, Ciancia E, Muscatello L. Extensive solitary fibrous tumor of the retropharyngeal space. Head Neck 2006; 28: 270-4. [CrossRef]
- 3. El-Sayed IH, Eisele DW, Yang TL, Iezza G. Solitary fibrous tumor of the retropharynx causing sleep apnea. Am J Otolaryngol 2006; 27: 259-62. [CrossRef]
- Witkin GB, Rosai J. Solitary fibrous tumor of the upper respiratory tract. A report of six cases. Am J Surg Pathol 1991; 15: 842-8. [CrossRef]
- Alawi F, Stratton D, Freedman PD. Solitary fibrous tumor of the oral soft tissues: a clinicopathologic and immunohistochemical study of 16 cases. Am J Surg Pathol 2001; 25: 900-10. [CrossRef]
- 6. Dogan E, Erdag TK, Ikiz AO, Guneri A, Sarioglu S. Intramasseteric solitary fibrous tumor. J Craniofac Surgery 2013; 24: 157-9. [CrossRef]
- 7. Ülkü ÇH, Varsak YK, Yılmaz O. Solitary fibrous tumor of the supraclavicular region. Turk Arch Otolaryngol 2014; 52: 151-4. [CrossRef]
- 8. Kim HJ, Lee HK, Seo JJ, Kim HJ, Shin JH, Jeong AK, et al. MR imaging of solitary fibrous tumors in the head and neck. Korean J Radiol 2005; 6: 136-42. [CrossRef]
- 9. Elbuluk O, Abemayor E, Sepahdari AR. Solitary fibrous tumor of the larynx: case report demonstrating the value of MRI in guiding surgical management. Clin Imaging 2013; 37: 1119-21. [CrossRef]
- 10. Gold JS, Antonescu CR, Hajdu C, Ferrone CR, Hussain M, Lewis JJ, et al. Clinicopathologic correlates of solitary fibrous tumor. Cancer 2002; 94: 1057-68. [CrossRef]
- 11. Cervenka B, Villegas B, Sinha U. Solitary fibrous tumor of the postcricoid region: a case report and literature review. Case Rep Otolaryngol 2013; 2013: 908327. [CrossRef]
- 12. Nielsen GP, O'Connell JX, Dickersin GR, Rosenberg AE. Solitary fibrous tumor of soft tissue: a report of 15 cases, including 5 malignant examples with light microscopic, immunohistochemical, and ultrastructural data. Mod Pathol 1997; 10: 1028-37.